

Hematology Analysis Report



Patient: BELLA Species: Canine Patient ID: 251229006
 Client: BANGOT Gender: Female Sample No.: 05
 Doctor: MT ABIGAIL LINOG Age: Time of analysis: 2025/12/29 14:10

| Para. | Current result | | Ref. Ranges |
|-------|---|-------------------------|-------------|
| WBC | WBC | 16.82 $10^9/L$ | 5.32-16.92 |
| | Neu# | 10.43 $10^9/L$ | 3.05-12.10 |
| | Lym# | 3.06 $10^9/L$ | 0.70-4.95 |
| | Mon# H | 3.31 $10^9/L$ | 0.20-1.38 |
| | Eos# L | 0.00 $10^9/L$ | 0.04-1.28 |
| | Bas# | 0.02 $10^9/L$ | 0.00-0.13 |
| | Neu% | 0.620 | 0.420-0.840 |
| | Lym% | 0.182 | 0.060-0.400 |
| | Mon% H | 0.197 | 0.025-0.120 |
| | Eos% L | 0.000 | 0.003-0.110 |
| RBC | Bas% | 0.001 | 0.000-0.010 |
| | RBC | 5.99 $10^{12}/L$ | 5.20-8.69 |
| | HGB | 146 g/L | 115-201 |
| | HCT | 0.440 | 0.350-0.600 |
| | MCV | 73.4 fL | 60.0-77.5 |
| | MCH | 24.3 pg | 20.0-27.0 |
| | MCHC | 332 g/L | 300-380 |
| PLT | RDW-CV | 0.135 | 0.113-0.189 |
| | RDW-SD | 37.2 fL | 29.1-55.1 |
| | PLT L | 86 $10^9/L$ | 140-520 |
| | MPV | 9.3 fL | 7.6-16.1 |
| | PDW | 15.7 | 13.8-17.9 |
| | PCT L | 0.80 mL/L | 1.20-7.00 |
| | P-LCC L | 19 $10^9/L$ | 25-180 |
| RET | P-LCR | 0.226 | 0.100-0.570 |
| | IPF H | 40.4 % | 0.4-17.1 |
| | RET# | 34.1 $10^9/L$ | 9.0-115.0 |
| | RET% | 0.57 % | 0.16-1.95 |
| | IRF | 11.4 % | 0.0-45.1 |
| | LFR | 88.6 % | 56.0-100.0 |
| | MFR | 8.9 % | 0.0-26.0 |
| RHE | HFR | 2.5 % | 0.0-22.0 |
| | RHE | 23.0 pg | 20.0-28.3 |

The results only applies to this test sample.

Test Instrument: Mindray BC-60R Vet

Time of Printing: 2025-12-29 14:55:34



PETVET CENTRAL VETERINARY CLINIC
 UPTOWN, CAGAYAN DE ORO CITY
 09162359535

Global Pioneer of Comprehensive Animal Medical Solutions

Better healthcare for all - Since 1991

mindray
 animal care

Hematology Analysis Report



| | | | | | |
|----------|------------------|----------|--------|-------------------|------------------|
| Patient: | BELLA | Species: | Canine | Patient ID: | 251229006 |
| Client: | BANGOT | Gender: | Female | Sample No.: | 05 |
| Doctor: | MT ABIGAIL LINOG | Age: | | Time of analysis: | 2025/12/29 14:10 |

Operator:



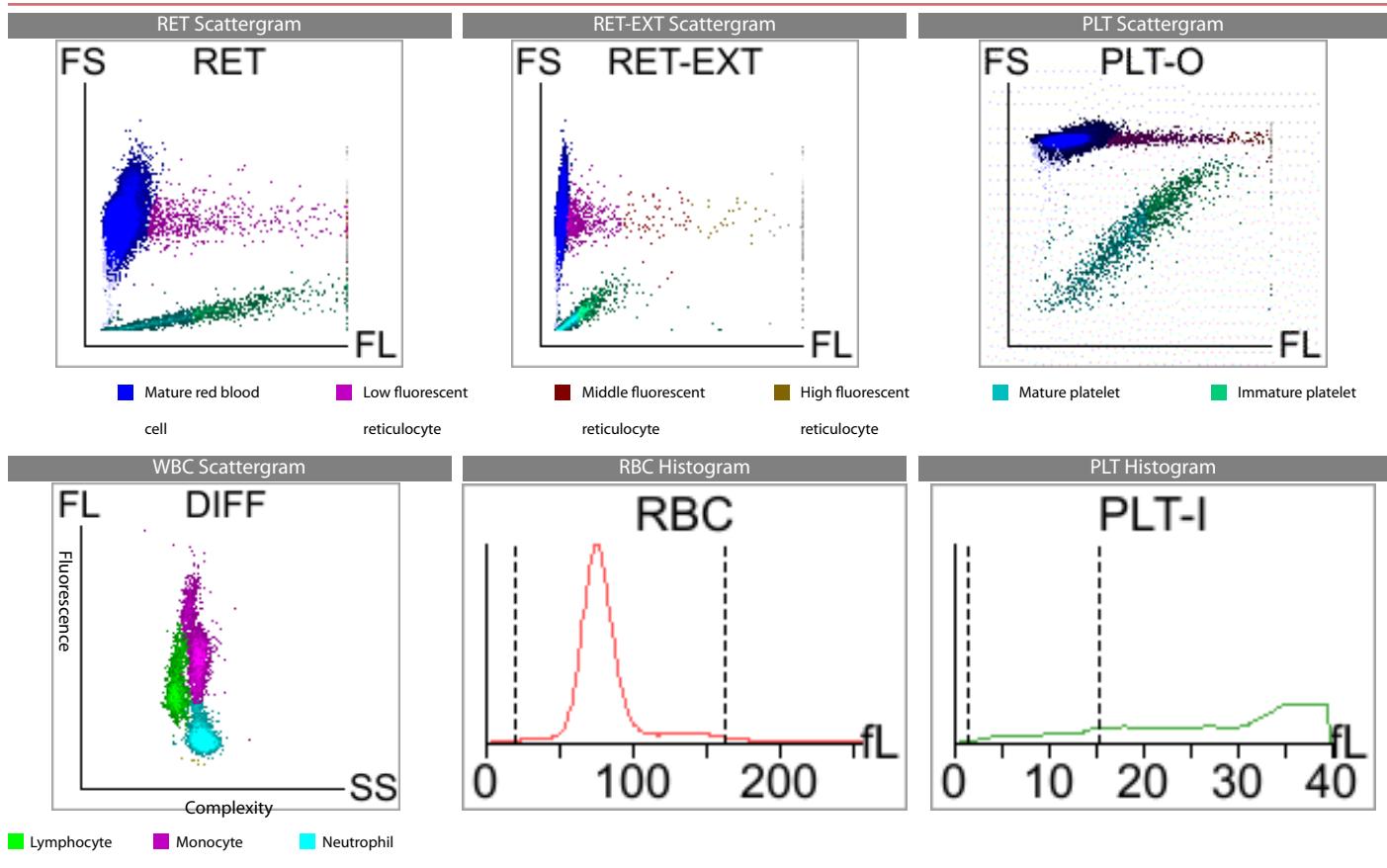

Diagnosis implications: Monocytosis, Lipid Particles

Thrombocytopenia

Band cell suspected

Report Explain.

Monocytosis

It occurs in stress response or corticosteroid response, bacterial/fungal/protozoal infections, immune-mediated diseases, paraneoplastic reactions (such as lymphoma), monocytic leukemia, etc

Thrombocytopenia

It occurs in pseudo-reduction caused by PLT clump, infection, hemorrhage, disseminated intravascular coagulation, immune-mediated diseases, drug treatment, and tuberculosis of bone marrow

Band cell suspected

Possible presence of band cells and/or toxic neutrophils, and it occurs in infection and inflammation

Lipid Particles

Possible presence of lipid particles, and it occurs in hyperlipidemia caused by obesity, excessive diet, abnormal lipid metabolism, lymphatic blockage, and treatment

Note: Due to the complexity and individuality of disease diagnosis, the report interpretation is only for your reference. Please consult your doctors for clinical diagnosis results.
The results only applies to this test sample.

Test Instrument: Mindray BC-60R Vet

Time of Printing: 2025-12-29 14:55:34



PETVET CENTRAL VETERINARY CLINIC
UPTOWN, CAGAYAN DE ORO CITY
09162359535

Global Pioneer of Comprehensive Animal Medical Solutions
Better healthcare for all - Since 1991

mindray
animal care