

Hematology Analysis Report



Patient: LOLOY Species: Feline Patient ID: 20260208002
 Client: CARREON Gender: Male Sample No.: 10
 Doctor: Age: 3Years Time of analysis: 2026/02/11 15:22

Para.		Current result		Ref. Ranges		2026/02/09	
WBC Para.	WBC	12.15	10 ⁹ /L	3.46-17.50		8.62	
	Neu#	7.69	10 ⁹ /L	1.95-11.50		2.46	
	Lym#	3.52	10 ⁹ /L	0.73-7.40		5.53	
	Mon#	0.58	10 ⁹ /L	0.06-0.98		0.28	
	Eos#	0.24	10 ⁹ /L	0.04-1.48		0.29	
	Bas#	0.11	10 ⁹ /L	0.00-0.25		0.05	
	Neu%	0.633		0.300-0.835		0.285	
	Lym%	0.290		0.070-0.600		0.642	
	Mon%	0.048		0.008-0.080		0.033	
	Eos%	0.020		0.005-0.115		0.034	
	Bas%	0.009		0.000-0.023		0.006	
RBC Para.	RBC	L	3.33	10 ¹² /L	6.30-11.82		2.19
	HGB	L	73	g/L	90-160		42
	HCT	R	0.275		0.260-0.502		0.162
	MCV	HR	82.7	fL	34.0-55.0		74.1
	MCH	H	22.0	pg	11.0-18.0		19.3
	MCHC	LR	265	g/L	285-384		259
	RDW-CV	HR	0.300		0.142-0.266		0.288
	RDW-SD	HR	90.9	fL	22.0-39.6		74.8
PLT Para.	PLT	L	90	10 ⁹ /L	140-595		152
	MPV	H	19.8	fL	8.6-18.4		18.9
	PDW		16.0		12.0-17.5		15.0
	PCT		1.78	mL/L	1.50-9.00		2.88
	IPF		10.7	%	0.7-28.0		29.5
RET Para.	RET#	H	308.7	10 ⁹ /L	4.0-52.0		53.0
	RET%	H	9.27	%	0.05-0.90		2.42
	IRF	H	64.7	%	0.0-33.0		56.5
	LFR	L	35.3	%	66.0-100.0		43.5
	MFR	H	36.4	%	0.0-25.8		20.7
	HFR	H	28.3	pg	0.0-8.5		35.8
	RHE	H	22.8	pg	14.2-21.5		22.8

Operator:

The results only applies to this test sample. Test Instrument: Mindray BC-60R Vet Time of Printing: 2026-02-11 15:29:21



PETVET CENTRAL VETERINARY CLINIC
 UPTOWN, CAGAYAN DE ORO CITY
 09162359535

Global Pioneer of Comprehensive Animal Medical Solutions
 Better healthcare for all - Since 1991

mindray
 animal medical



Hematology Analysis Report

Patient: LOLOY Species: Feline Patient ID: 20260208002
 Client: CARREON Gender: Male Sample No.: 10
 Doctor: Age: 3Years Time of analysis: 2026/02/11 15:22



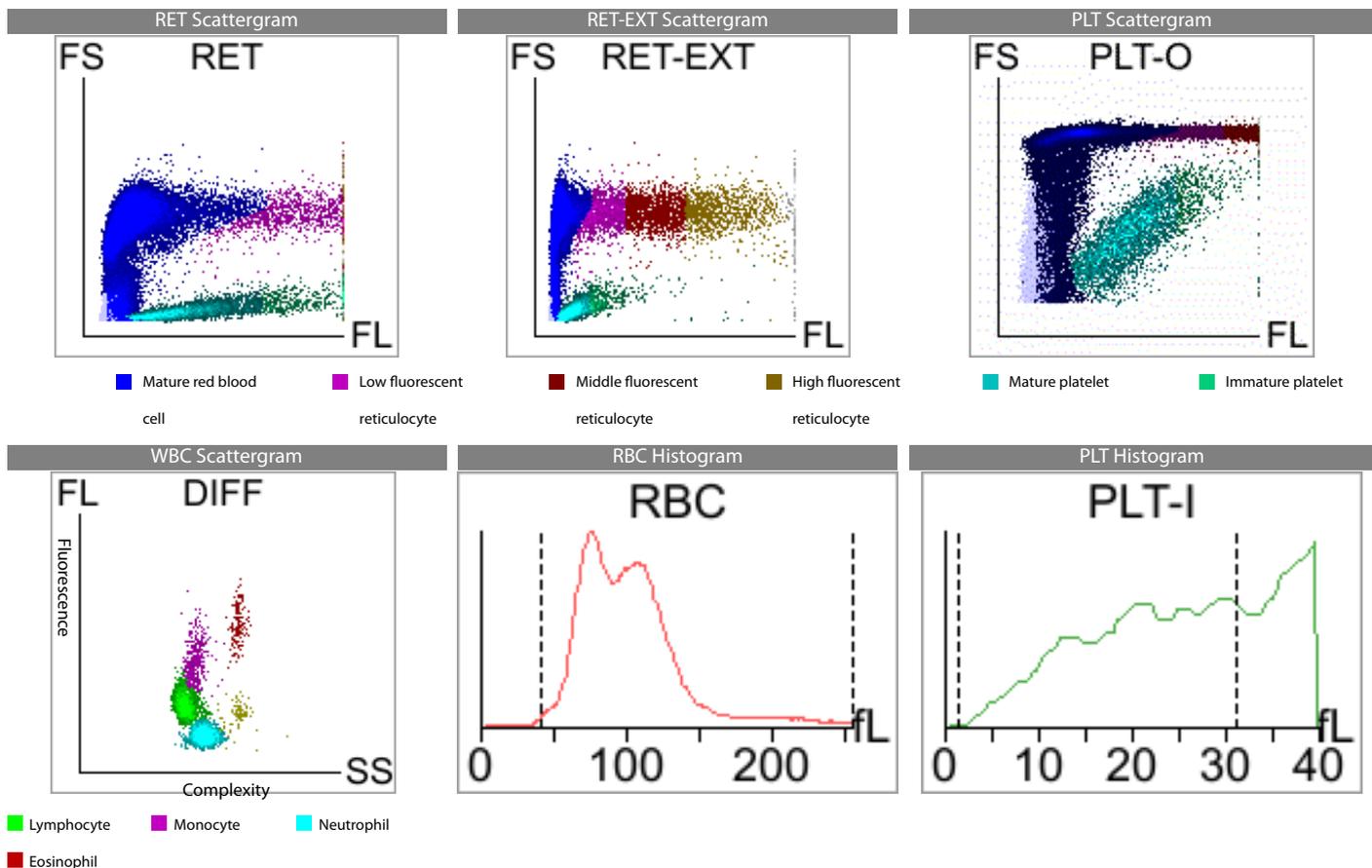

Diagnosis implications:

Macrocytosis
Dimorphic Population

Thrombocytopenia

RBC Histogram Abn.

Report Explan.

Macrocytosis

It occurs in regenerative anemia, megaloblastic anemia, and myelodysplasia

Thrombocytopenia

It occurs in pseudo-reduction caused by PLT clump, infection, hemorrhage, disseminated intravascular coagulation, immune-mediated diseases, drug treatment, and tuberculosis of bone marrow

RBC Histogram Abn.

RBC volume change

Dimorphic Population

Presence of two or more RBC groups in the peripheral blood, and it occurs in blood transfusion, sideroblastic anemia, iron deficiency anemia after treatment, and megaloblastic anemia after treatment

Note: Due to the complexity and individuality of disease diagnosis, the report interpretation is only for your reference. Please consult your doctors for clinical diagnosis results. The results only applies to this test sample.

Test Instrument: Mindray BC-60R Vet Time of Printing: 2026-02-11 15:29:21



PETVET CENTRAL VETERINARY CLINIC
 UPTOWN, CAGAYAN DE ORO CITY
 09162359535

Global Pioneer of Comprehensive Animal Medical Solutions
 Better healthcare for all - Since 1991

mindray
 animal medical