Hematology Analysis Report



Patient:	CINDY	Species:	Canine	Patient ID:	260811002
Client:	ABAYON	Gender:	Female	Sample No.:	02
Doctor:	DR. CORNEJO	Age:	8Months	Time of analysis:	2026/08/11 09:15

	Para.		Current result		Ref. Ranges
WBC Para.	WBC	H	30.34	10^9/L	6.00-17.00
	Neu#	H	19.45	10^9/L	3.20-12.30
	Lym#	H	6.07	10^9/L	0.80-5.30
	Mon#	H	2.06	10^9/L	0.00-1.50
	Eos#	H	2.76	10^9/L	0.00-1.50
	Neu%		0.641		0.430-0.850
	Lym%		0.200		0.090-0.400
	Mon%		0.068		0.000-0.100
	Eos%		0.091		0.000-0.100
RBC Para.	RBC		5.59	10^12/L	5.10-8.50
	HGB		130	g/L	110-195
	HCT		0.363		0.325-0.580
	MCV		64.9	fL	60.0-76.0
	MCH		23.3	pg	20.0-27.0
	MCHC		359	g/L	300-380
	RDW-CV	H	0.174		0.108-0.172
	RDW-SD		46.1	fL	29.1-46.3
PLT Para.	PLT	L	59	10^9/L	117-490
	MPV		10.8	fL	7.6-14.1
	PDW		15.4		12.0-17.5
	PCT	L	0.64	mL/L	0.90-5.20
	P-LCC		26	10^9/L	25-148
	P-LCR		0.442		0.115-0.550

Operator:

The results only applies to this test sample. Test Instrument:Mindray BC-30 Vet Time of Printing:2026-08-11 09:35:31

PETVET CENTRAL VET CLINIC – BARRA
ZONE 4, BARRA, OPOL, MISAMIS ORIENTAL
0927 569 8880

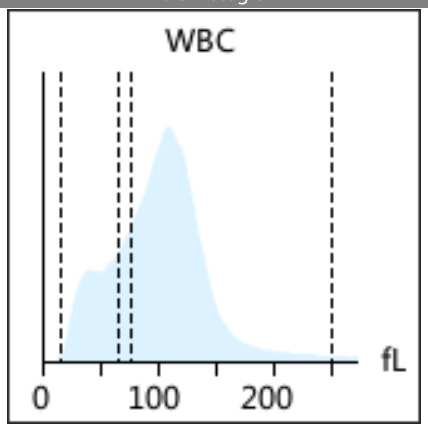
Global Pioneer of Comprehensive Animal Medical Solutions
Better healthcare for all - Since 1991

mindray
animal medical

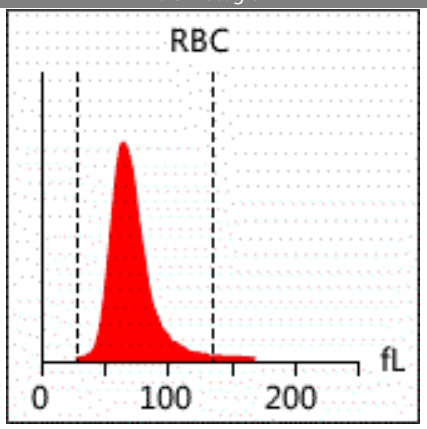
Hematology Analysis Report

Patient:	CINDY	Species:	Canine	Patient ID:	260811002
Client:	ABAYON	Gender:	Female	Sample No.:	02
Doctor:	DR. CORNEJO	Age:	8Months	Time of analysis:	2026/08/11 09:15

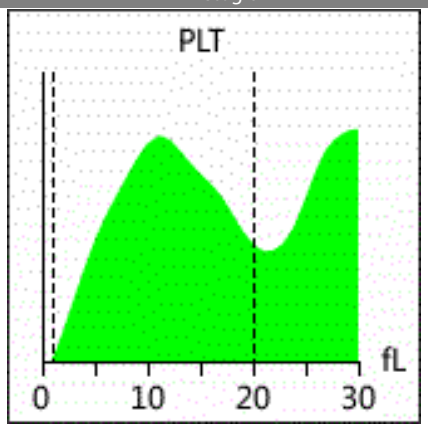
WBC Histogram



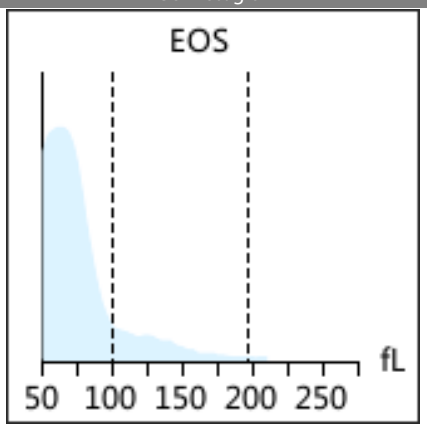
RBC Histogram



PLT Histogram



EOS Histogram



Diagnosis implications:

Leucocytosis

Thrombocytopenia

Neutrophilia

Eosinophilia

Report Explan.

Leucocytosis	It occurs in bacterial infection, burn, post-operation, malignant tumor, leukemia, etc
Neutrophilia	It occurs in stress response or corticosteroid response, inflammation, granulocytic leukemia, and immune-mediated diseases
Eosinophilia	It occurs in allergy, parasite infection, eosinophilic gastroenteritis/colitis, infectious diseases, and tumors (such as mast cell tumors)
Thrombocytopenia	It occurs in pseudo-reduction caused by PLT clump, infection, hemorrhage, disseminated intravascular coagulation, immune-mediated diseases, drug treatment, and tuberculosis of bone marrow

Note: Due to the complexity and individuality of disease diagnosis, the report interpretation is only for your reference. Please consult your doctors for clinical diagnosis results.

The results only applies to this test sample. Test Instrument:Mindray BC-30 Vet Time of Printing:2026-08-11 09:35:31

PETVET CENTRAL VET CLINIC – BARRA
ZONE 4, BARRA, OPOL, MISAMIS ORIENTAL
0927 569 8880

Global Pioneer of Comprehensive Animal Medical Solutions
Better healthcare for all - Since 1991
mindray animal medical